



**Clinical Image** 

## Compound odontoma diagnosed by imaging in routine consultation: a case report

Dieiferson Thiers Oliveira Carneiro<sup>1</sup>, Diego Thiers Oliveira Carneiro<sup>1,\*</sup>, Jessika Fontoura Marques<sup>1</sup>

- <sup>1</sup> OralDents, Fortaleza, CE, Brazil.
- <sup>2</sup> Post-graduate Program in Pathology, Federal University of Ceara, Fortaleza, CE, Brazil.
- \* Correspondence: diego\_thiers@hotmail.com.

Abstract: Not applied.

Keywords: Compound odontoma; Oral surgery; Panoramic radiographic.

**Citation:** Carneiro DTO, Carneiro DTO, Marques JF. Compound odontoma diagnosed by imaging in routine consultation: a case report. Brazilian Journal of Dentistry and oral Radiology. 2022 Jan-Dec;1: bjd6.

doi: https://doi.org/10.52600/2965-8837.bjdor.2022.1.bjd6

Received: 2 March 2022 Accepted: 5 April 2022 Published: 6 May 2022



**Copyright:** This work is licensed under a Creative Commons Attribution 4.0 International License (CC BY 4.0).

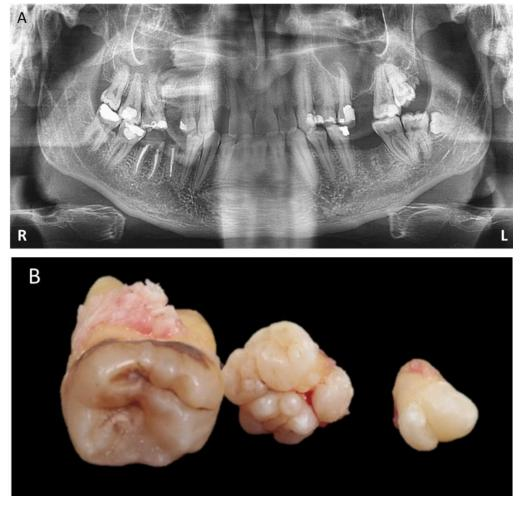

**Figure 1:** Cone-beam computed tomography showing the residual root fragment within the left maxillary sinus area (A and B).

In this panoramic radiographic image, we present the case of a 40-year-old male patient with normosystemic health, who visited the dental office for routine evaluation without reporting pain or any discomfort (Figure 1A and 1B). During the intraoral physical examination, a discreet increase in volume was observed in the vestibular and palatal regions around the second upper left molar. Subsequently, a panoramic radiograph was taken to assess possible bone or dental involvement in the mentioned region. The radiographic image revealed a radiopaque structure resembling multiple small dental structures, indicative of a compound odontoma. Additionally, another noteworthy finding was the presence of a fourth molar in the mandible on the left side.

Odontomas are considered developmental dental anomalies, representing malformations rather than true neoplasms [1]. The identification of an odontoma in conjunction with a supernumerary fourth molar adds complexity to the clinical scenario, especially as this fourth molar is located at the level of the ascending ramus of the mandible. The proposed treatment plan involved the surgical removal of the upper left third molar, compound odontoma, and supernumerary lower left molar. Odontoma removal is typically recommended to prevent potential complications such as impaction, cyst formation, or disturbance in the eruption of adjacent teeth. The decision for surgical intervention is guided by the understanding that odontomas, although benign, can lead to significant dental and oral health concerns if left untreated-ed [1-2].

The identification of a fourth molar in the mandible further contributes to the uniqueness of this case. Supernumerary molars can pose challenges, potentially affecting dental arch alignment and causing occlusal problems. In the context of this specific case, the removal of the supernumerary molar was considered an integral part of the comprehensive treatment plan to address the identified anomalies. The absence of reported symptoms by the patient highlights the importance of routine dental examinations in detecting and addressing dental anomalies at an early stage, preventing potential complications [1-3]. The interdisciplinary nature of this case, involving both oral and maxillofacial surgery, underscores the need for collaboration between dental specialists to ensure optimal patient care.

In conclusion, the clinical tomographic image showcases a unique case involving a compound odontoma and a supernumerary fourth molar in a normosystemic 40-year-old male patient. The proposed treatment plan, encompassing the surgical removal of the odontoma, upper left third molar, and supernumerary lower left molar, reflects a comprehensive approach to address the identified dental anomalies and promote long-term oral health. This case exemplifies the significance of regular dental evaluations in early anomaly detection and underscores the collaborative ef-forts within the field of surgical dentistry.

Funding: None.

**Research Ethics Committee Approval:** We affirm that the participant consented to the research by endorsing a clear consent document, and the investigation adhered to the ethical standards outlined in the Helsinki Declaration.

Acknowledgments: None.

Conflicts of Interest: None.

Supplementary Materials: None.

## References

- Nelson BL, Thompson LD. Compound odontoma. Head Neck Pathol. 2010 Dec;4(4):290-1. Epub 2010 Jun 9. PMID: 20533004.
- Vizuete-Bolaños MX, Salgado-Chavarria F, Ramírez-Martínez CM, Ramos-Nieto JJ, Vazquez-Dávalos NM. Compound odontoma associated with a calcifying odontogenic cyst. Case report and systematic review. J Stomatol Oral Maxillofac Surg. 2022 Jun;123(3):e97-e105. PMID: 34687949.

3. Gusmão JNFM, Carneiro DTO. Conservative Surgical Treatment of Large Complex Odontoma in the Mandible in child: a case report. Brazilian Journal of Case Reports. 2022 Jan-Dec;1:bjd2.